# Management of Dentigerous Cyst in a Pediatric Patient, A Case Report **A Question of Timeliness**

Amukamara, Q DMD, Ferguson, F DDS, One Brooklyn Health **Interfaith Medical Center-Department of Dental Medicine** 



#### **INTRODUCTION**

Dentigerous cysts (DC), also known as follicular cysts, are benign odontogenic cysts that typically arise from developmental factors. DCs appear on imaging as a distinct radiolucency around the crown of an unerupted or impacted tooth, resulting from changes in the reduced enamel epithelium enclosing the tooth crown. Primarily occurring in the mandible (70% of cases), DCs are generally asymptomatic, with patients often seeking attention due to delayed tooth eruption or facial swelling. DCs might remain unnoticed until incidentally found.

#### Consults

Orthodontic/ Oral Surgery/ Oral Pathology

## **Differential Diagnosis**

**Dentigerous Cyst** Odontogenic Keratocyst (OKC) Unicystic Ameloblastoma Adenomatoid Odontogenic Tumor

### **Management Scenarios**

### **Patient Information**

Two-parent household (father/mother) and younger sibling

Social and Dental History: Mother, father, and

children Spanish speaking (must use translator)

No dental home; Brushes 1x per day unsupervised

AM; irregular dental visits

**One Brooklyn Health** 

Medical History: WNL, Medications: None,

Allergies: NKDA; Diet: in between meal snacking and carbonated drinks

### Examination

EOE: WNL TMJ Evaluation: WNL OH/Gauze Test: visible plaque/debris Gingival Diagnosis: healthy gingiva Occlusion: Anterior cross-bite: (8,9,24,25), moderate crowding, Angle class: 3 OB: 10%, OJ: 1mm, 3:O, 4: Rotated Caries and restorations: 5-O (approximate to pulp), 14:0 composite, 19: 0 occlusal composite, 30: 0 composite, 6/22: impacted

### **Actual Scenario:**

- Untimely visits and Late management
- Predictable and Preventable Costs
- Increase responsibility of payer
- Increase complexity of care (Ortho) **Desired Scenario:**
- Timely visits
- Secondary Prevention
- Early care
- Less invasive care
- Decrease costs
- Health equity at home
- More predictable outcomes

### Improving Care Management

-	_		

This common oral health scenario highlights the need for timely engagement of consumers and healthcare practitioners. Payers utilizing technology are in the best position to drive this goal – a partnership of consumers and healthcare practitioners

### Radiograph: 11 yo F Date: 8/2022

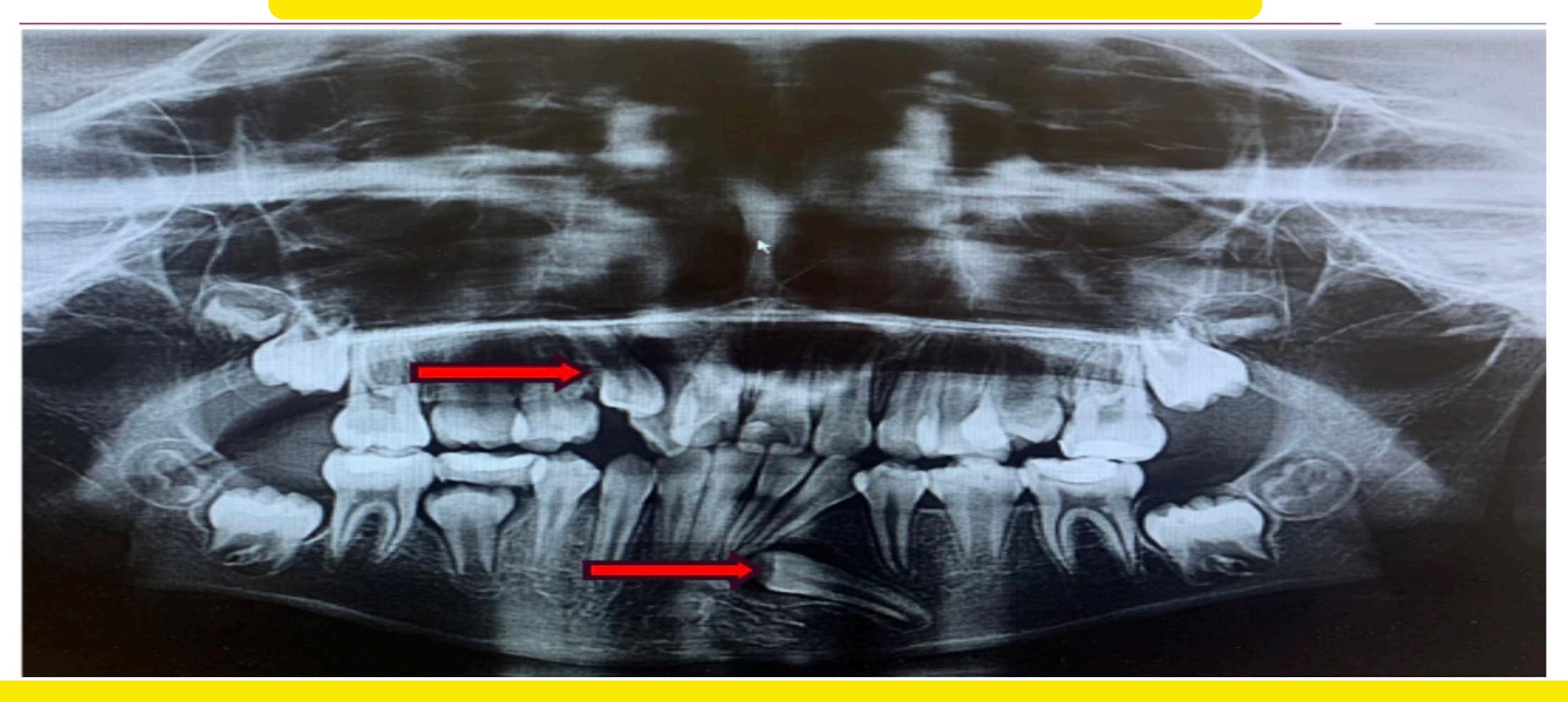

Presented at the 99th Annual Session of the Greater New York Dental Meeting in 2023.